MedOne Education

E-textbooks in medicine

https://medone-education.thieme.com

Uwe Stehle

Senior Sales Manager Institutional Sales uwe.stehle@thieme.de +49 711 8931 939

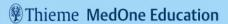

Home

My MedOne





> Login > Sign up for access from home

> Enter access code > Further subject areas

MedOne **Education**



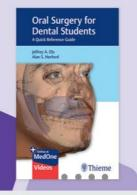

Oral Surgery for Dental Students

A Quick Reference Guide

Jeffrey A. Elo Alan S. Herford

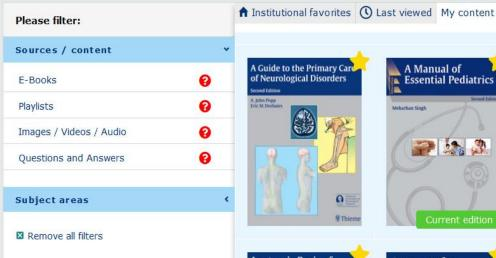

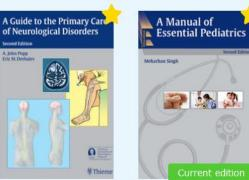







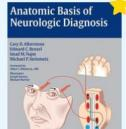



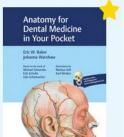



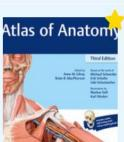



Home

My MedOne





> Login > Sign up for access from home

> Enter access code > Further subject areas

MedOne **Education**



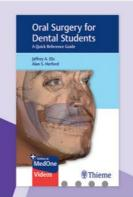

Oral Surgery for Update info-box can be closed for more space.

Alan S. Herford

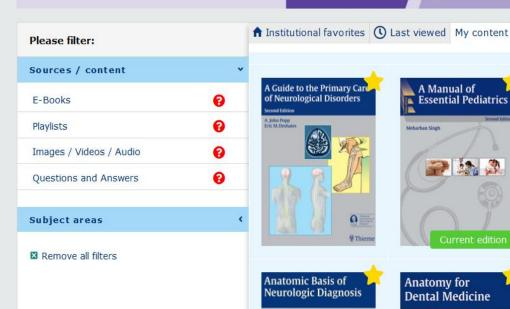

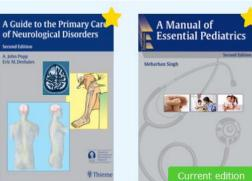





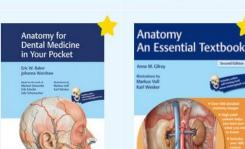





An Evidence-based Approach

to Vitamins and Minerals

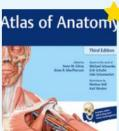



Home

My MedOne





- > Login > Sign up for access from home
- > Enter access code > Further subject areas

Currently 114 textbooks

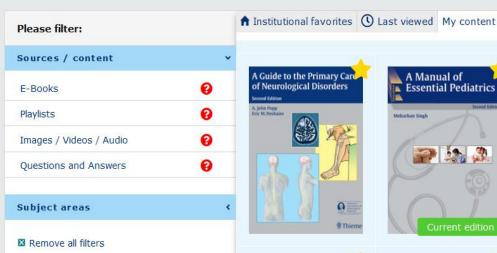

added during

the year



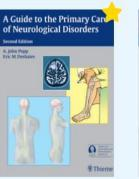



A Manual of

Essential Pediatrics

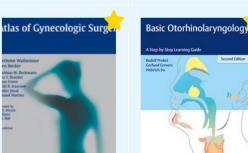







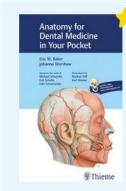



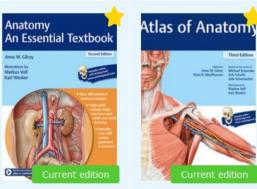







Home

My MedOne



> Login > Sign up for access from home

> Enter access code > Further subject areas

Register for access from home

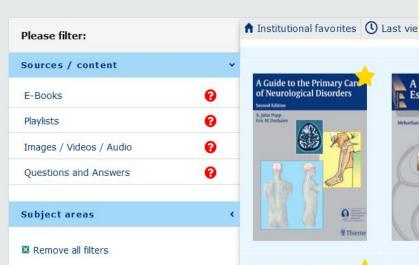

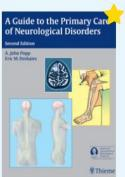









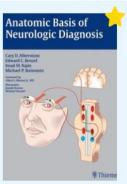



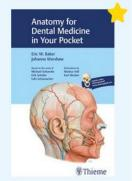

















Home

My MedOne





- > Login > Sign up for access from home
- > Enter access code > Further subject areas

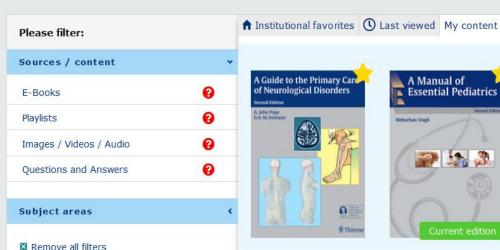

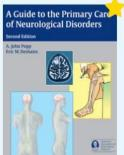





Anatomy for Dental Medicine

in Your Pocket





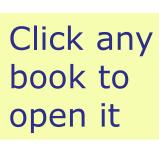

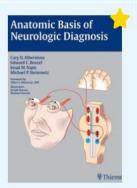

tlas of Gynecologic Surger



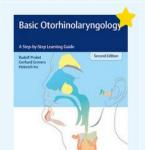

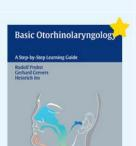

#Thieme





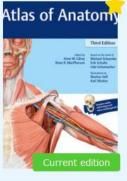



A \blacksquare

Q

Anatomy for Dental Medicine in Your Pocket

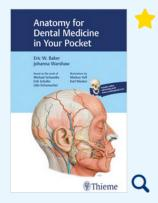

Source: Baker E, Warshaw J, Schünke M et al., ed. 1st Edition. Thieme; 2018. doi:10.1055/b-005-148827

E Content Images Q Hits

1 Skull

2 Vertebral Column

Spinal Curvature: Lateral View

Cervical and Thoracic Vertebrae: Superior view

Lumbar Vertebra and Sacrum: Superior View

Cervical Vertebral Column: Midsagittal View

Cervical Vertebral Column and Skull: Posterior View

Cervical Vertebral Column and Skull: Posterior View (Laminae Cut)

Cervical Vertebral Column and Skull: Posterior View (Tectorial Membrane Cut)

Cervical Vertebral Column and Skull: Posterior View (Cruciform Ligament Cut)

Search within this E-Book

2 Vertebral Column

2 Vertebral Column + Playlist

Quick access

Spinal Curvature: Lateral View|Cervical and Thoracic Vertebrae: Superior view|Lumbar Vertebra and Sacrum: Superior View|Cervical Vertebral Column: Midsagittal View | Cervical Vertebral Column and Skull: Posterior View | Cervical Vertebral Column and Skull: Posterior View (Laminae Cut) | Cervical Vertebral Column and Skull: Posterior View (Tectorial Membrane Cut)|Cervical Vertebral Column and Skull: Posterior View (Cruciform Ligament Cut)|Atlantoaxial Joint: Superior View | Atlantoaxial Joint: Oblique Anterior View

Spinal Curvature: Lateral View

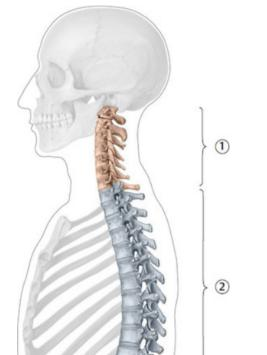

Click on any book to browse the content...

A \blacksquare

Anatomy for Dental Medicine in Your Pocket

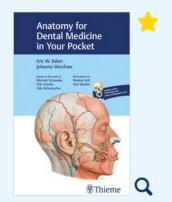

Source: Baker E, Warshaw J, Schünke M et al., ed. 1st Edition. Thieme; 2018. doi:10.1055/b-005-148827

Search within this E-Book

2 Vertebral Column

2 Vertebral Column + Playlist

Quick access

Spinal Curvature: Lateral View|Cervical and Thoracic Vertebrae: Superior view|Lumbar Vertebra and Sacrum: Superior View|Cervical Vertebral Column: Midsagittal View | Cervical Vertebral Column and Skull: Posterior View | Cervical Vertebral Column and Skull: Posterior View (Laminae Cut) | Cervical Vertebral Column and Skull: Posterior View (Tectorial Membrane Cut)|Cervical Vertebral Column and Skull: Posterior View (Cruciform Ligament Cut)|Atlantoaxial Joint: Superior View | Atlantoaxial Joint: Oblique Anterior View

Spinal Curvature: Lateral View

= Content Images Q Hits 1 Skull 2 Vertebral Column Spinal Curvature: Lateral View

Cervical and Thoracic Vertebrae: Superior view

Lumbar Vertebra and Sacrum: Superior View

Cervical Vertebral Column: Midsagittal Cervical Vertebral Column and Skull:

Posterior View Cervical Vertebral Column and Skull:

Posterior View (Laminae Cut) Cervical Vertebral Column and Skull: Posterior View (Tectorial Membrane

Cervical Vertebral Column and Skull: Posterior View (Cruciform Ligament Cut)

Cut)

(1) 2

TOC, images and hitlist in separate tabs

A





Q

Anatomy for Dental Medicine in Your Pocket

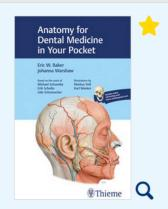

Source: Baker E, Warshaw J, Schünke M et al., ed. 1st Edition. Thieme; 2018. doi:10.1055/b-005-148827

E Content Images Q Hits

1 Skull

2 Vertebral Column

Spinal Curvature: Lateral View

Cervical and Thoracic Vertebrae: Superior view

Lumbar Vertebra and Sacrum: Superior View

Cervical Vertebral Column: Midsagittal View

Cervical Vertebral Column and Skull: Posterior View

Cervical Vertebral Column and Skull: Posterior View (Laminae Cut)

Cervical Vertebral Column and Skull: Posterior View (Tectorial Membrane Cut)

Cervical Vertebral Column and Skull: Posterior View (Cruciform Ligament Cut)

Search within this E-Book

2 Vertebral Column

2 Vertebral Column + Playlist

Quick access

Spinal Curvature: Lateral View|Cervical and Thoracic Vertebrae: Superior view|Lumbar Vertebra and Sacrum: Superior View|Cervical Vertebral Column: Midsagittal View | Cervical Vertebral Column and Skull: Posterior View | Cervical Vertebral Column and Skull: Posterior View (Laminae Cut) | Cervical Vertebral Column and Skull: Posterior View (Tectorial Membrane Cut)|Cervical Vertebral Column and Skull: Posterior View (Cruciform Ligament Cut)|Atlantoaxial Joint: Superior View | Atlantoaxial Joint: Oblique Anterior View

Spinal Curvature: Lateral View

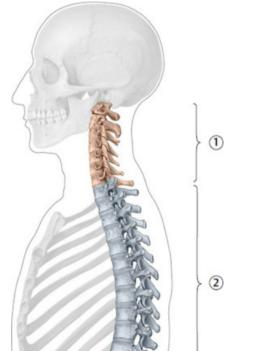

Save articles as pdf

A \blacksquare

Anatomy for Dental Medicine in Your Pocket

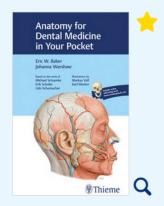

Source: Baker E, Warshaw J, Schünke M et al., ed. 1st Edition. Thieme; 2018. doi:10.1055/b-005-148827

= Content Images Q Hits

1 Skull

2 Vertebral Column

Spinal Curvature: Lateral View

Cervical and Thoracic Vertebrae: Superior view

Lumbar Vertebra and Sacrum: Superior View

Cervical Vertebral Column: Midsagittal

Cervical Vertebral Column and Skull: Posterior View

Cervical Vertebral Column and Skull: Posterior View (Laminae Cut)

Cervical Vertebral Column and Skull: Posterior View (Tectorial Membrane Cut)

Cervical Vertebral Column and Skull: Posterior View (Cruciform Ligament Cut)

Search within this E-Book

2 Vertebral Column

2 Vertebral Column + Playlist

Quick access

Spinal Curvature: Lateral View|Cervical and Thoracic Vertebrae: Superior view|Lumbar Vertebra and Sacrum: Superior View|Cervical Vertebral Column: Midsagittal View | Cervical Vertebral Column and Skull: Posterior View | Cervical Vertebral Column and Skull: Posterior View (Laminae Cut) | Cervical Vertebral Column and Skull: Posterior View (Tectorial Membrane Cut)|Cervical Vertebral Column and Skull: Posterior View (Cruciform Ligament Cut)|Atlantoaxial Joint: Superior View | Atlantoaxial Joint: Oblique Anterior View

Spinal Curvature: Lateral View

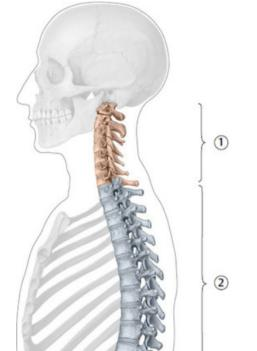

Click images to view them in separate viewer











AUDIO/IMAGE/VIDEO





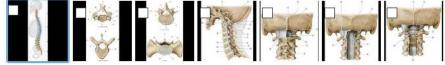















Click to copy image to powerpoint or move it to your "playlist".

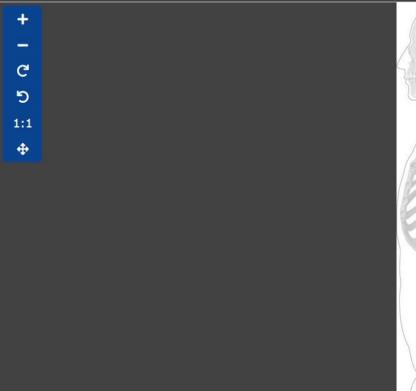

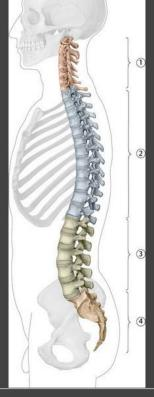

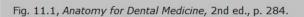



Home

My MedOne

Searching in E-Books





> Login > Sign up for access from home

> Enter access code > Further subject areas









A Manual of Essential Pediatrics



Source: 2nd Edition. Thieme; 2013.

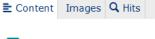

Introduction to Pediatrics

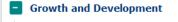

Growth of Various Body Systems and Organs

Physical Growth

Brain Growth

Process of Development

Delayed Speech

Developmental Delay

Correlates of Cognition

Cifted Child (Child Deadining)

Search within this E-Book

Growth and Development > Brain Growth

Brain Growth + Playlist

The birth weight of a newborn is 5% of the weight of an adult, while the weight of the brain at birth is approximately 70% of an adult brain. Therefore, almost two-thirds of the brain growth is completed during fetal life. Maternal health and nutrition during pregnancy (especially intake of omega-3 fatty acids and docosahexaenoic acid [DHA]) have profound effects on the growth of the brain in utero. During the first year of life, 15% of the brain growth assure (impressing a flat profound effects on the growth of the brain in utero. During the first year of life, 15% of the brain growth assure (impressing a flat profound effects on the growth of the brain in utero. During the first year of life, 15% of the brain growth is achieved during 1 to 3 years of a growth assure (impressing a life profound effects) while the other 15% of brain growth is achieved during 1 to 3 years of a growth is completed. Table 2.3 c

Table 2.3 Head circumference in children under the age of 5 years (10th-90th percentile)

Age	Head circumference (cm)	Growth velocity
Birth	32.0-35.5	-
3 mo	38.0-41.5	2 cm/mo
1 y	43.5-46.5	2 cm/3 mo
3 y	46.8-50.3	1 cm/6 mo
5 y	48.1-51.5	1 cm/y
Adult	55-56	
Abbreviations: d, day(s); mo, month(s); y, year(s).		

Selecting text opens menu to highlight it or save a note in personal account.



Home

My MedOne

Searching in E-Books



Enlarge table



> Login | > Sign up for access from home

> Enter access code > Further subject areas











A Manual of Essential Pediatrics

Cifted Child (Child Deadining)

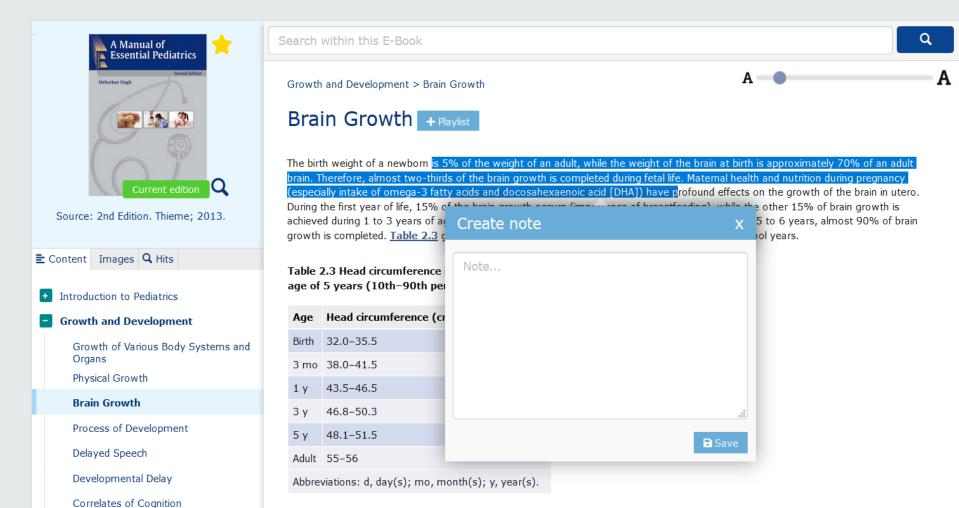

Date

Relevance



Thieme IP Account

Home

My MedOne

brain stem

Search

> Login > Sign up for access from home

> Enter access code > Further subject areas

Your search: X brain stem

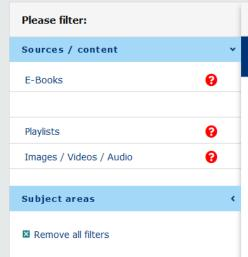

enter any search term into the box and click "Search"

E-Books 125 E-Books found with hits for "brain stem"

Neuro-Ophthalmology Illustrated, 3rd Edition [2019]

Authors: Valérie Biousse et al.

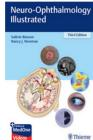

Current edition

Specific Neurologic Syndromes

Specific Neurologic Syndromes Neuro Ophthalmology Illustrated Diplopia Specific Neurologic Syndromes Specific Neurologic Syndromes Associated neurologic symptoms and signs localize the diplopia to the brainstem Specific neurologic syndromes need to be known because of their highly localizing...

Disorders Commonly Encountered in Neuro-Ophthalmology

...associated with specific neuro ophthalmologic manifestations Patients with common neurologic disorders such as multiple sclerosis brain tumors stroke traumatic brain injuries or systemic diseases such as vasculitis infections or cancer may present with visual loss... ...strokes traumatic brain ...

The Diagnosis of Binocular Diplopia

...face with elevation and distortion of the left orbit b Axial CT scan of the brain bone window showing fibrous dysplasia involving the frontal bone and the cheeks Surgical debulking is... ...sixth nerve They may be difficult to see on routine brain MRI and will be easily missed if the MRI scan...

Principles of Medical Physiology, 2nd Edition [2016]

Authors: Sabyasachi Sircar

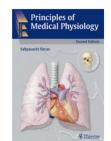

Spinal Cord and Brain Stem

Spinal Cord and Brain stem Principles of Medical Physiology Central Nervous System Spinal Cord and Brain Stem Spinal Cord and Brain Stem Spinal Cord In cross section the spinal cord presents gray matter aggregation of cell bodies.....fibers carry the information from the hypothalamus and brain

Anatomy of the Central Nervous System

...Nervous System Anatomy of the Central Nervous System The central nervous system consists of the brain Fig 95 1 and the spinal cord Fig 95 10 The further subdivisions of the... brain are shown in Fig 95 2 The medulla oblongata pons and the midbrain together constitute... the brain stem The... brain

Diencephalon

...nucleus which is particularly large in man The intralaminar nuclei receive ascending fibers from the brain reticular formation and are relay stations for the spinoreticulothalamic pain fibers The midline nuclei are...

Thieme MedOne Education

& Thieme IP Account

Home

My MedOne

brain stem

Search

- > Login > Sign up for access from home
- > Enter access code > Further subject areas

Your search: x brain stem

Your filters: X Media



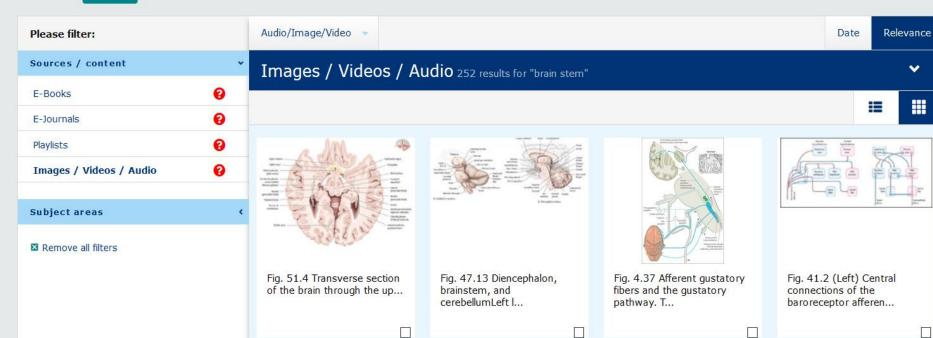

Filter results for images or videos

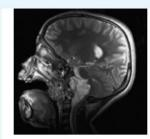

Fig. 5.8 Sagittal T2-weighted magnetic resonance image demonstra...

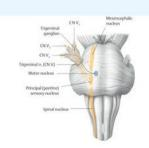

Fig. 32.2 Central nuclei of the trigeminal nerve (cranial nerve ...

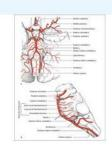

Fig. 4.57 Blood supply of the brainstem. (a) Basal view. (b) Lat...

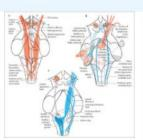

Fig. 4.55 Fiber connections in the brainstem, dorsal view. (a) E...

Home

My MedOne





> Login > Sign up for access from home

> Enter access code > Further subject areas

"Playlists" allow creation of personal content collections

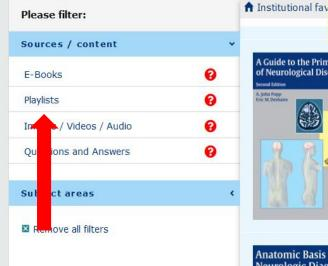

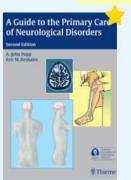













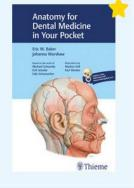



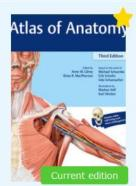





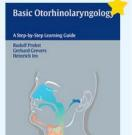





Home

My MedOne

searching

0

Uwe Stehle

Logout

Your filters: X My playlists

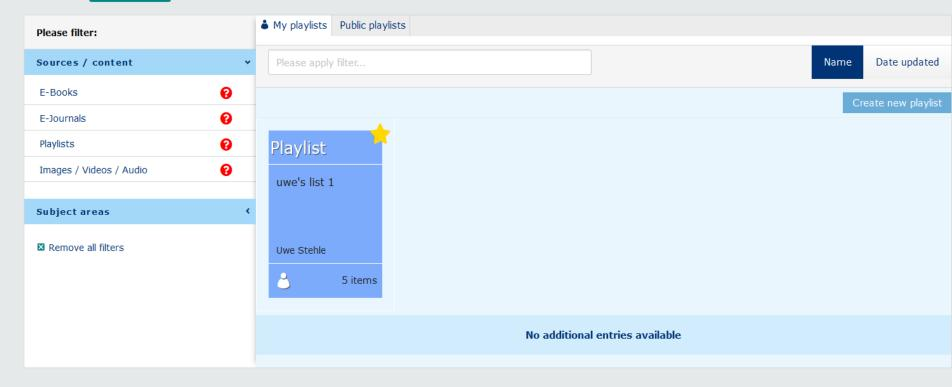

Imprint Terms of Trade Data Privacy Statement Disclaimer

v2.57.1 © Copyright 2016 - 2020, Thieme Medical Publishers, Inc. All Rights Reserved

Thieme Publishers Contact FAQ

Thieme MedOne Education

Home

My MedOne

Searchin

Search



å Uwe Stehle

Logout

Playlist created by: Uwe Stehle

UWe's list 1 Ana

🕂 Add URL

Revisit your saved content and share lists

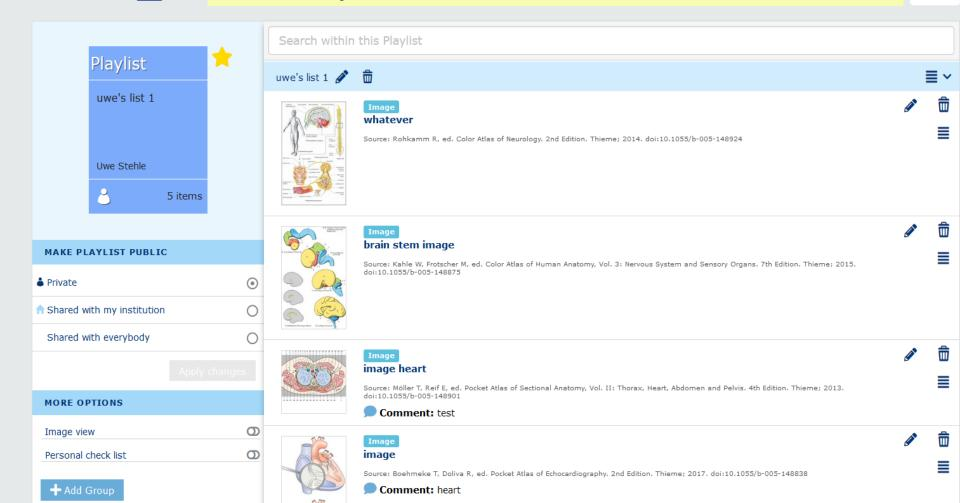

Home

My MedOne





> Login > Sign up for access from home

> Enter access code > Further subject areas

Access the training center with Q&A

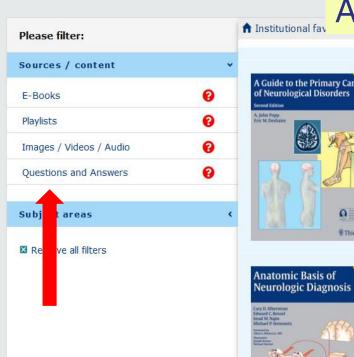

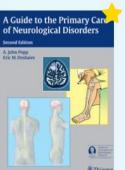





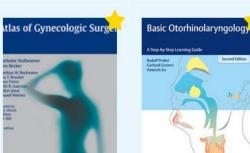







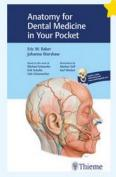

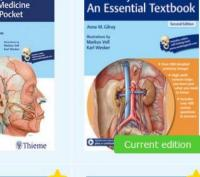

Anatomy

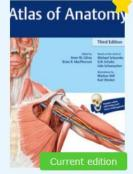





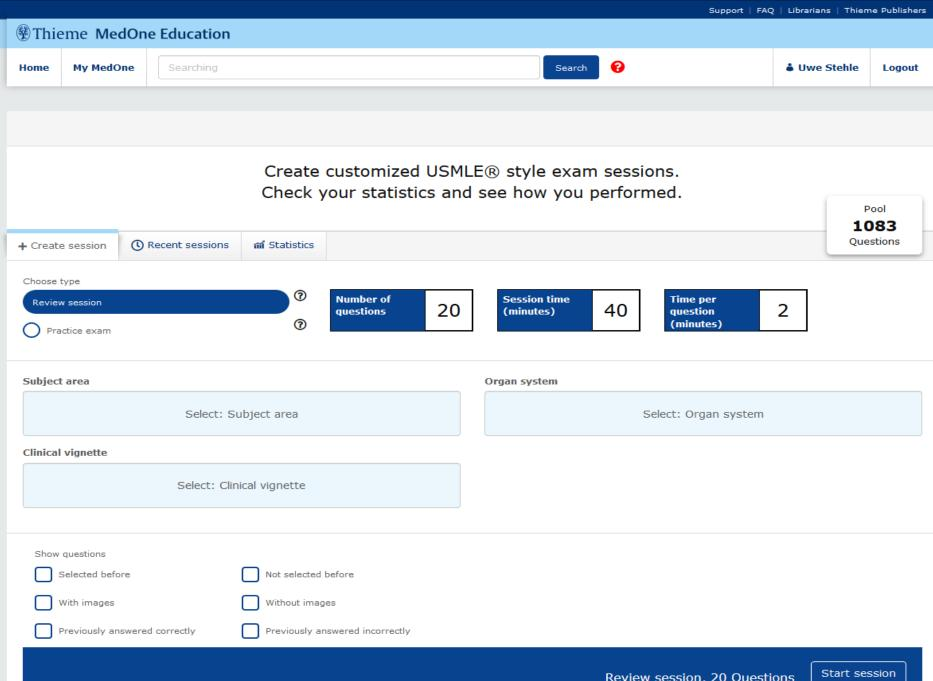

Home

My MedOne

Searching





& Uwe Stehle

Logout

< Back

Get instant feedback...

Question

Question 2 of 20

Identify the region indicated by the brackets.

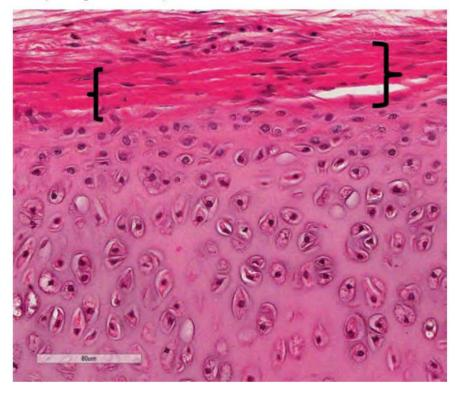

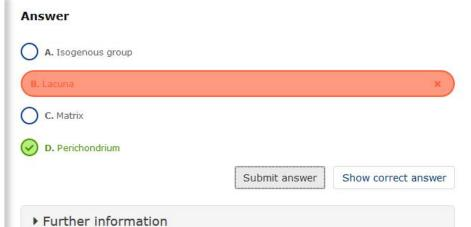

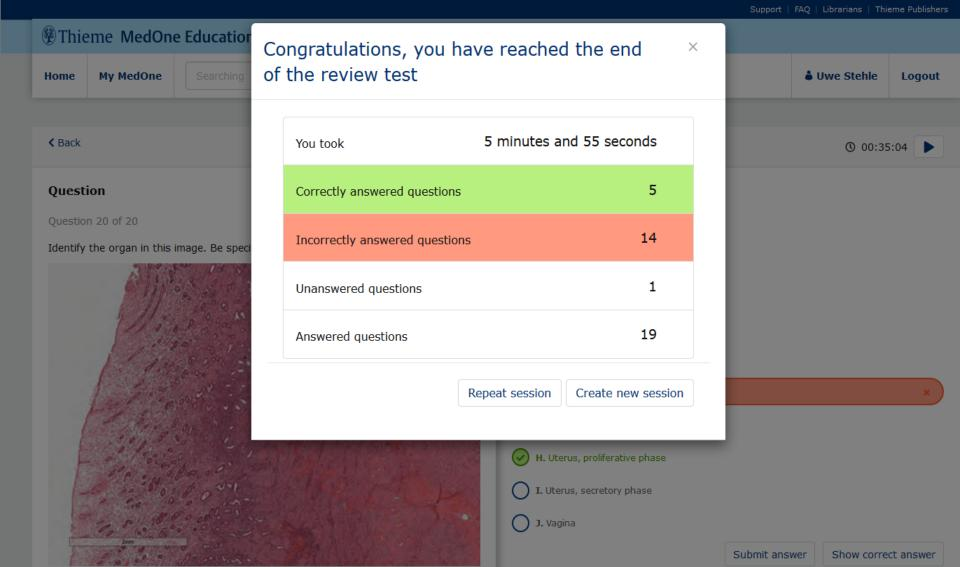

... and an overview on your results

ormation

Welcome to **MedOne**

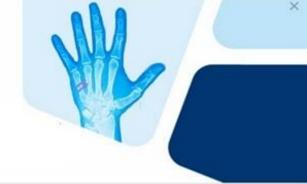

Summary

- Download images directly to powerpoint
- Watch video content
- Download e-book chapters as pdf
- •Set up "access from home"
- Create and share "playlists"
- Train yourself in the Q&A section
- •Get the MedOne App (for iOS or Android) for mobile access

App Store Preview

This app is only available on the App Store for iOS devices.



MedOne 17+

Thieme Publishers

Free

Download the app and login with your "access from home" to save content and use it mobile.

Screenshots

iPhone iPad



Search in E-Books Downloaded (1) Q Search in E-Books X E-Books X Nsurg **Advanced Pediatric** Craniocervical Surgery Douglas L. Brockineyer; 2005; 1st Edition DOWNLOAD Advanced Techniques in Image-**Guided Brain and Spine Surgery** Isabelle M. Germano; 2002; 1st Edition 12.5 MB DOWNLOAD Al-Mefty's Meningiomas Franco DeMonte et al.; 2011; 2nd Edition 26.7 MB DOWNLOAD 53 0

9:07 AM

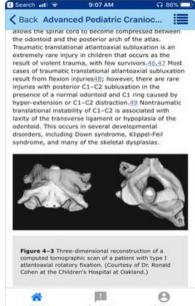

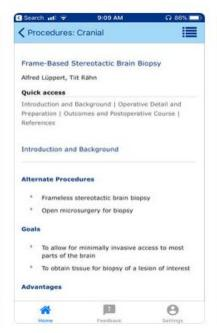

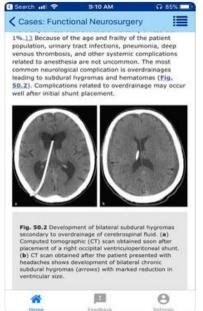



Do you have any questions?

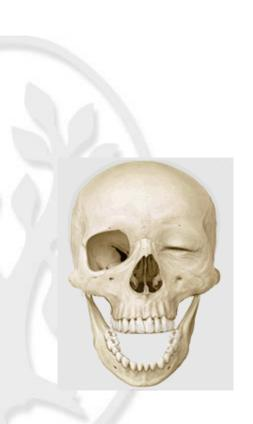

Uwe Stehle

Senior Sales Manager Institutional Sales uwe.stehle@thieme.de +49 711 8931 939